## Some eye affections of the animals presented to Veterinary Clinics of COVAS, Palampur



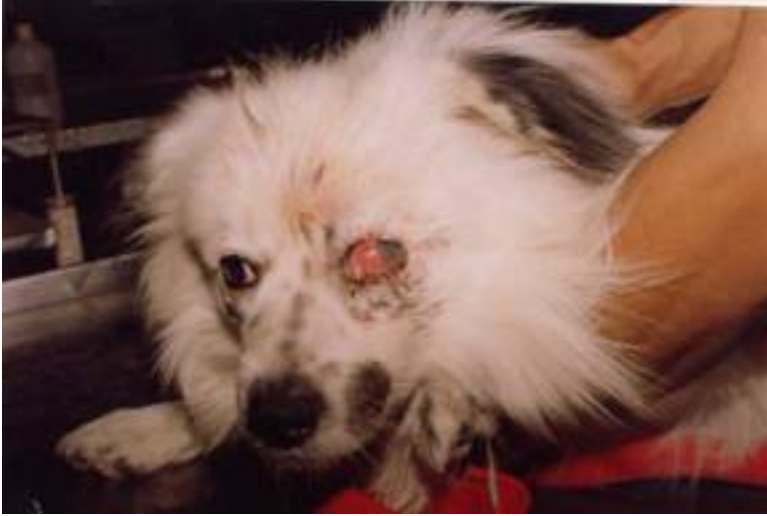

**Traumatic proptosis of the eyeball of a dog  
nictitating membrane of a dog**

**Prolapse of**



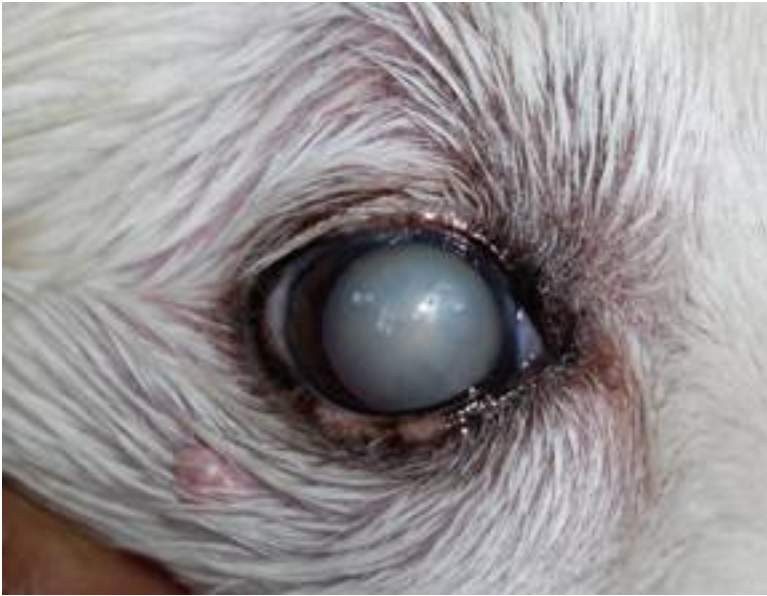

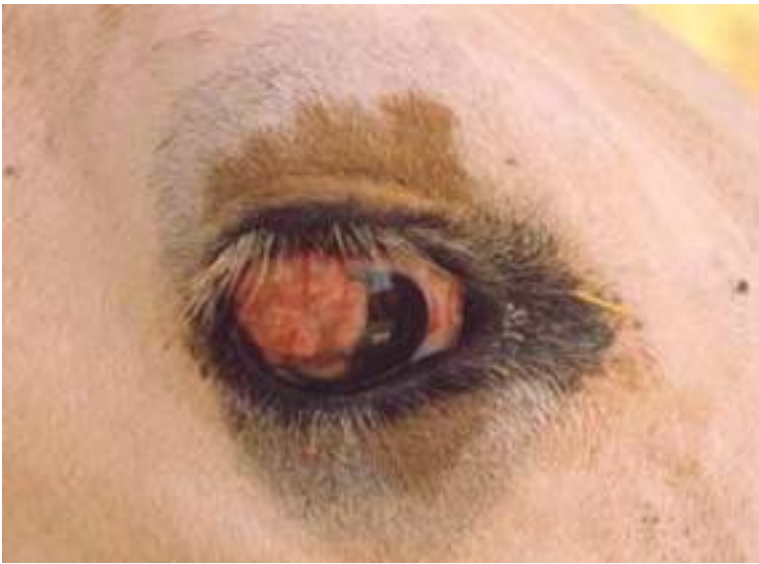

**Cataract in a dog**

**Corneal tumour in a bullock**



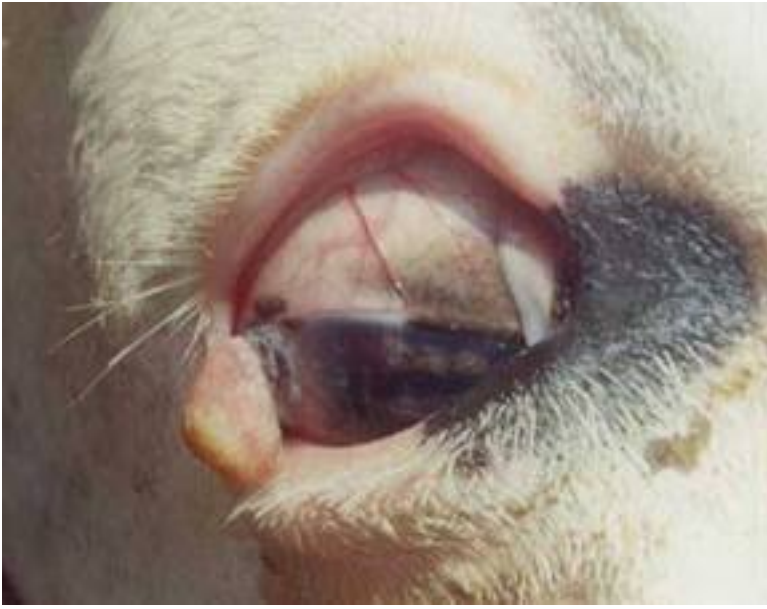

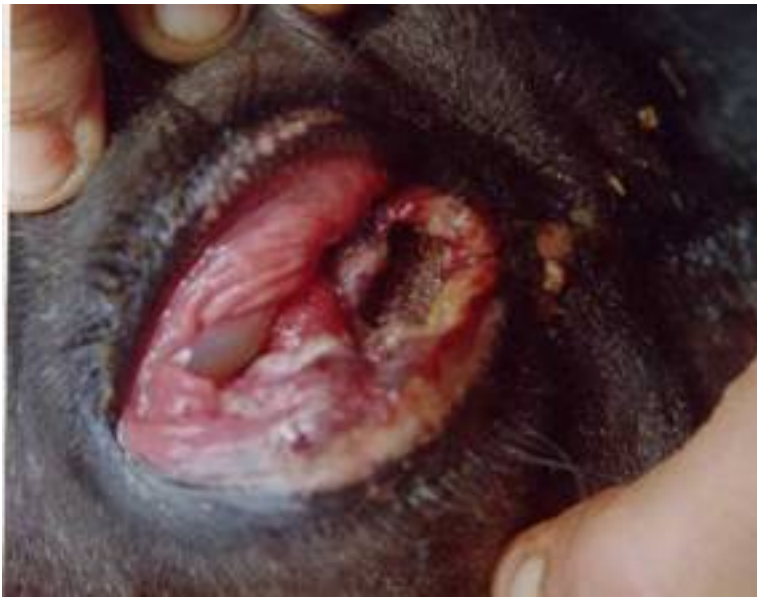

**Scleral tumour in a bullock  
wound of conjunctiva in a cow**

**Maggot-infested**